

EQUINEW FES 310

Clinical Cases

Clinical cases are examples of injuries that have been successfully treated with FES. Specific cases were selected because they were treated exclusively with the FES modality and have documentation of the treatment progress. These examples are offered only as an overview of a specific case, which may or may not apply to another similar case. Each clinical case will provide specific issues unique to that particular horse.

“German”

9-yr old Warmblood gelding

Severe Left Shoulder Atrophy

5 FES Treatments to infraspinatus and supraspinatus and 2 FES Treatments to the thorax over 9 days



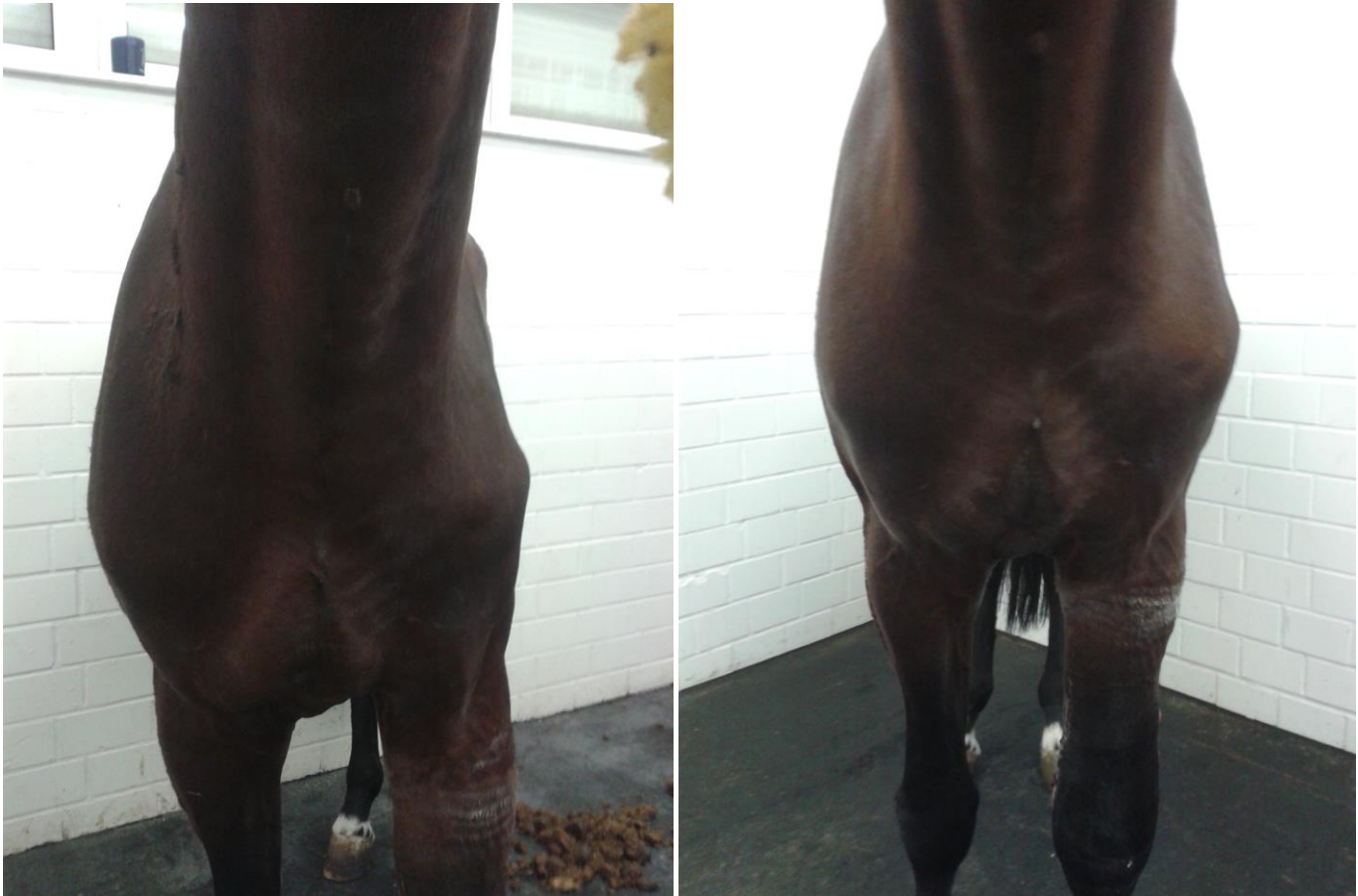

6 months later with Twice Monthly FES Treatments

